2/8

FIG. 3



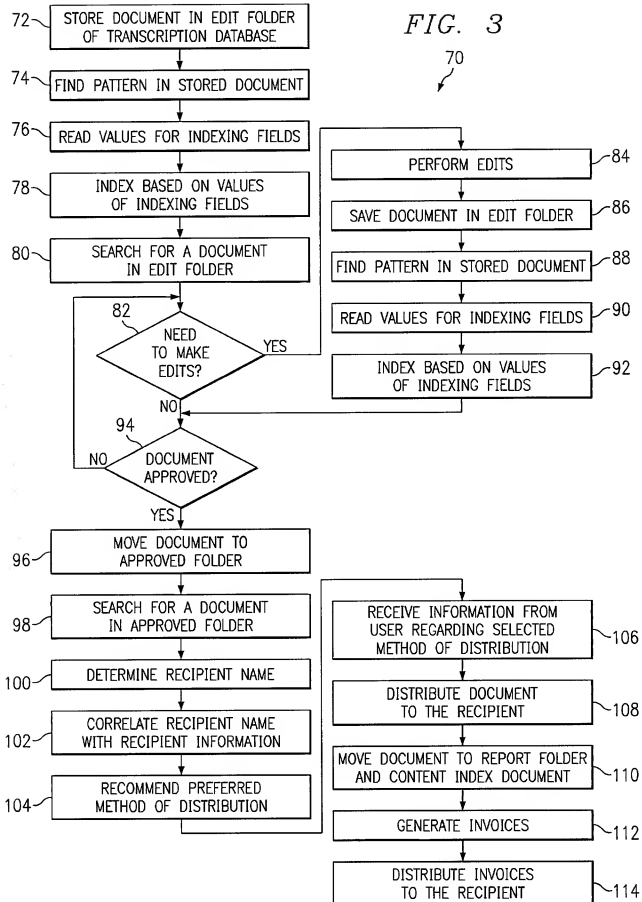

3/8

USER INTERFACE

120

FIG. 4

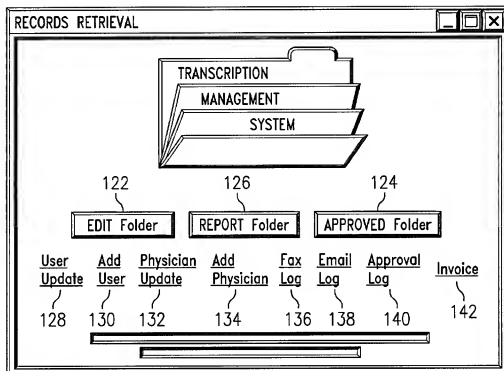

FIG. 6C

FAX NUMBER CONFIRMATION

Search By

Total Entries of Physician "GLENN WHEELLESS, M.D./WHEELLESS": 3 Page 1 of 1

Physician Contact	Office	City	Phone	Fax		Send
Glenn Wheelless	Medical City	Dallas	555-6789	555-6790	170	
Glen Wheelless	Pro Plaza	Chicago	555-0022	555-0023	170	
Glenda Wheelless	Medical Pkwy	NY	555-1189	555-1188	170	

First Page | Previous Page | Next Page | Last Page

☐ Edit Folder
☐ Approved Folder
☐ Report Folder
☐ Email Log
☐ Fax Log

Home Page
 Logout

157 155

4/8

























FIG. 5A

DOCUMENTS IN EDIT FOLDER

Search By Patient Name

146 144

Total Transcripts: 140 Page 1 of 14

Patient Name	Chart	Date	Physician	MRI/CT	Update ¹⁴⁸	Process ¹⁵²	Approve
Adam Jones	070	10/15/01	Wheeless	MRI OF THE LUMBAR SPINE WITHOUT CONTRAST	 150		
John Doe	085	10/17/01	Wheeless	MRI OF THE LUMBAR SPINE WITHOUT CONTRAST			
Ben Davis	092	10/11/01	Neel	CT OF THE ABDOMEN AND PELVIS			
Jane Smith	151	10/18/01	Campbell	CEREBRAL MRI WITHOUT AND WITH CONTRAST			
Larry Boyd	153	10/19/01	Wheeless	MRI OF THE LEFT SHOULDER WITH INTRA-ARTICULAR GADOLINIUM			
Mary Evans	291	10/19/01	Webb	LEFT SHOULDER ARTHROGRAM			
Gary Sands	098	10/15/01	Wheeless	MRI OF THE HIPS			
Mike Foster	124	10/11/01	Snow	LIMITED SINUSES CT WITHOUT CONTRAST			

First Page | Previous Page | Next Page | Last Page

154 ☐ Approved Folder ☐ Report Folder ☐ Email Log ☐ Fax Log

FIG. 5B

5/8

DOCUMENTS IN APPROVED FOLDER

Search By Patient Name

158 156

Total Transcripts: 177 Page 1 of 18

Patient Name	Chart	Date	Physician	MRI/CT	151 Update	160 Process	161 Report
Joe Martinez	154	10/10/01	Snow	LIMITED SINUSES CT WITHOUT CONTRAST			
Sue Parson	065	10/09/01	Neel	MRI OF THE CERVICAL SPINE WITHOUT AND WITH CONTRAST			
Lisa Adams	021	10/08/01	Wheeless	CT OF THE LUMBAR SPINE POST-DISOGRAM			
Hal Nelson	068	10/08/01	Wheeless	CT OF THE LUMBAR SPINE POST-DISOGRAM			
Phil Kennedy	174	10/15/01	Webb	MRI OF THE LEFT SHOULDER WITH INTRA-ARTICULAR CONTRAST			
Ron Burns	501	10/15/01	Webb	LEFT SHOULDER GADOLINIUM ARTHROGRAM FOR INTRA-ARTICULAR CONTRAST			
Jack Wilder	276	10/19/01	Webb	ENHANCED MRI MRI OF THE LEFT THUMB			
Paula Key	088	10/11/01	Neel	MRI OF THE CERVICAL			

First Page | Previous Page | Next Page | Last Page

☐ Edit Folder
 ☐ Report Folder
 ☐ Fax Log
 ☐ Email Log

Home
 Logout

6/8

FIG. 6A

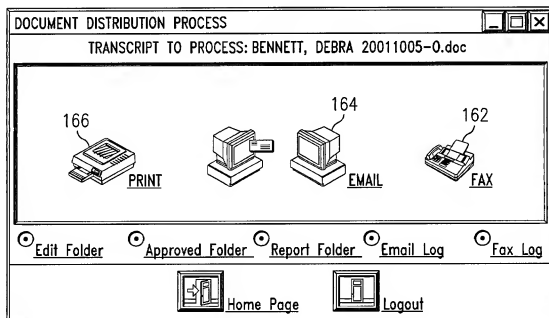

FIG. 6B












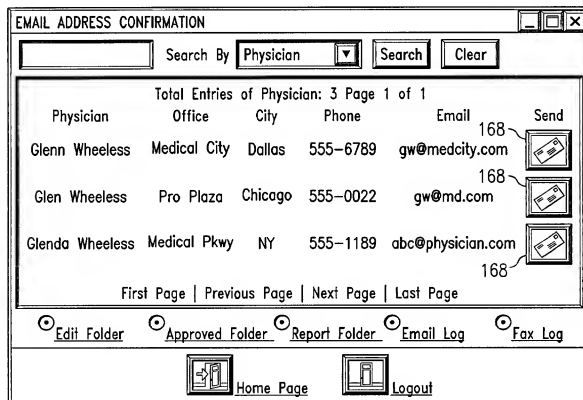

7/8

FIG. 7A

FAX LOG


Search By Physician Name

Total Entries in Fax Log: 420 Page 1 of 21 172 178

Physician	Fax Number	Patient	MRI	Date	Pages	Status	Resend
Campbell	555-0986	Jane Smith	CT OF THE HEAD WITHOUT CONTRAST	10/3/01 4:16:23 PM	0	Failed to send fax: Busy tone detected	
Campbell	555-0986	Kay Davis	CT OF THE FACIAL BONES	10/3/01 4:16:01 PM	0	Failed to send fax: Busy tone detected	
Webb	555-3333	Vic Barton	MRI OF THE RIGHT KNEE WITHOUT	10/3/01 3:54:50 PM	2	Fax sent successfully: Success	
Webb	555-3333	Mary Evans	MRI ARTHROGRAM OF THE LEFT	10/3/01 3:35:16 pm	1	Fax sent successfully: Success	
Campbell	555-0986	Meg Schmidt	CT OF THE HEAD WITHOUT CONTRAST	10/3/01 3:31:29 PM	0	Failed to send fax: Busy tone detected	
Campbell	555-0986	Sam Shipp	CT OF THE FACIAL BONES	10/3/01 3:31:01 PM	0	Failed to send fax: Busy tone detected	
Campbell	555-0986	Bea Wood	MRI OF THE BRAIN WITHOUT AND WITH C	10/3/01 2:48:39 PM	1	Fax sent successfully: Success	
Campbell	555-0986	Judy Elliot	MRI OF THE HEAD WITHOUT AND WITH	10/3/01 1:42:51 PM	2	Fax sent successfully: Success	
Campbell	555-0986	Jim McCall	MRI OF THE HEAD	10/3/01 1:40:25 PM	1	Fax sent successfully: Success	

First Page | Previous Page | Next Page | Last Page

☒ Edit Folder 154
 ☐ Approved Folder
 ☐ Report Folder
 ☐ Email Log
 ☐ Fax Log

 Home
  Logout








8/8

FIG. 7B

EMAIL LOG



Search By Physician

Total Entries of Email Log List: 16 Page 1 of 2 176 180

Physician	Email	Patient	Sender	Date	Status	MRI	Resend
Webb	web@md.com	Mary Evans	CONNIE	10/3/01 11:07:20 AM	EMAIL SENT SUCCESSFULLY	MRI OF THE LEFT KNEE	
Webb	web@md.com	Vic Barton	CONNIE	10/2/01 2:50:59 PM	EMAIL SENT SUCCESSFULLY	MRI OF THE RIGHT FOREFOOT	
Wheless	gw@med.com	Adam Jones	CONNIE	10/2/01 10:27:24 AM	EMAIL SENT SUCCESSFULLY	LIMITED CT SCAN OF THE NECK WITHOUT CONTRAST	
Neel	tn@phy.net	Ben Davis	CONNIE	9/28/01 11:59:12 AM	EMAIL SENT SUCCESSFULLY	CT OF THE ABDOMEN AND PELVIS WITH CONTRAST	
Campbell	bic@md.com	Bea Wood	CONNIE	9/28/01 11:50:07 AM	EMAIL SENT SUCCESSFULLY	CT OF THE BRAIN WITHOUT AND WITH CONTRAST	
Wheless	gw@med.com	Larry Boyd	CONNIE	9/27/01 12:27:46 PM	EMAIL SENT SUCCESSFULLY	MRI OF THE RIGHT SHOULDER	
Wheless	gw@med.com	Hal Nelson	CONNIE	9/26/01 5:47:15 PM	EMAIL SENT SUCCESSFULLY	MRI OF THE THORACIC SPINE WITHOUT CONTRAST	

First Page | Previous Page | Next Page | Last Page

☒ Edit Folder 154
 ☐ Approved Folder
 ☐ Report Folder
 ☐ Fax Log

 Home
  Logout